

Successful Implantation and Reconstruction of Chest Wall Invasion of Invasive Ductal Carcinoma of Breast

Fazli Yanik¹Yekta Altemur Karamustafaoglu¹Yener Yoruk¹¹Trakya University School of Medicine, Thoracic Surgery Department, Edirne, Turkey.

Abstract

Breast cancer (BC) is described as a malignant development that occurs in the structure of the mammary gland. BC is the most common cancer in women. It is the major causes of death from cancer. We present a 62-years-old female patient had left radical mastectomy + axillary lymph node curettage with a diagnosis of stage IIIA invasive ductal breast cancer 10 years ago. After adjuvant oncological treatment recurrence was detected in the chest wall. She successfully operated with hybrid reconstruction using both synthetic and autologous grafts.

KeyWords:

Breast Cancer, Chestwall, Reconstruction

Introduction

Breast cancer (BC) is described as a malignant development that occurs in the structure of the mammary gland. BC is the most common cancer in women. It is the major causes of death from cancer in the country, particularly in the western countries. BC is one of the few malignant tumors that can be screened and diagnosed as subclinical. As in most cancers, there is a multidisciplinary approach to BC that deals with many different branches of diagnosis and treatment [1,2].

Case Presentation

A 62-years-old female patient had left radical mastectomy + axillary lymph node curettage with a diagnosis of stage IIIA invasive ductal breast cancer 10 years ago. There was no significant finding in physical examination, laboratory findings, family history, past medical history, medications. Adjuvant chemotherapy and radiotherapy were performed and followed oncologically. She applied to our clinic with symptoms of pain on the left mastectomy incision and chest wall. Pathological fractures in the left 5,6,7 ribs, skin defect, tumoral thickening in the chest wall were detected in thorax CT images (Figure 1A,B). PET /CT images showed high FDG uptake (SUVmax: 6.4) only at the same location (Figure 1 C,D). The patient was discussed at the multidisciplinary council and the operation decision was taken considering local recurrence. In the operation; left 5,6, 7. The ribs and chest wall were resected by keeping the 4 cm surgical margin (Figure 2A). The chest wall defect was reconstructed with two titanium bars and a prolene mesh (Figure 2B). The skin defect was reconstructed with latissimus dorsi musculocutaneous flap (Figure 2C,D). The histopathologic examination result was metastasis of invasive ductal carcinoma with negative surgical margins. The patient is followed without any problems during the first postoperative year. Control chest CT and PET / CT were used in follow-up, pathological findings were not detected.

Discussion

The improvement in chest wall stability explains the postoperative mortality rates being no greater than 2% [1-3]. There are two ways to close defects: prosthetic or autologous tissue (pedicled muscular or musculocutaneous flaps) with excellent circulation support. There are commended reconstruction methods are the closure of defects by synthetic materials polytetrafluoroethylene mesh, polypropylene mesh, polyester mesh, composite prosthesis- methyl methacrylate bone cement, etc...), titanium osteosynthesis materials, and autologous materials (bone grafts, muscular transpositions, etc...) [3]. In our case we decided that the prosthetic titanium bar can stabilize the chest wall due to the size of the defect. Also for skin defect autologous musculocutaneous flap were used. Thus providing a hybrid reconstruction using both synthetic and autologous grafts.

The rate of locally recurrent breast cancer after apparently complete excision of stage I

Article Information

DOI: 10.31021/jcro.20181103
Article Type: Case Report
Journal Type: Open Access
Volume: 1 **Issue:** 1
Manuscript ID: JCRO-1-103
Publisher: Boffin Access Limited

Received Date: 14 November, 2017

Accepted Date: 28 December, 2017

Published Date: 12 January, 2018

*Corresponding author:

Fazli YANIK

Trakya Tıp Fakültesi

Göğüs Cerrahisi AD

22030/ Edirne/TURKEY

Tel/Fax: +90 284 2355936

E-mail: fazliyanik@hotmail.com

Citation: Yanik F, Karamustafaoglu YA, Yoruk Y. Successful Implantation and Reconstruction of Chest Wall Invasion of Invasive Ductal Carcinoma of Breast. J Cancer Res Oncobiol. 2018 Dec; 1(1):103.

Copyright: © 2018 Yanik F, et al. This is an open-access article distributed under the terms of the Creative Commons Attribution 4.0 International License, which permits unrestricted use, distribution, and reproduction in any medium, provided the original author and source are credited.

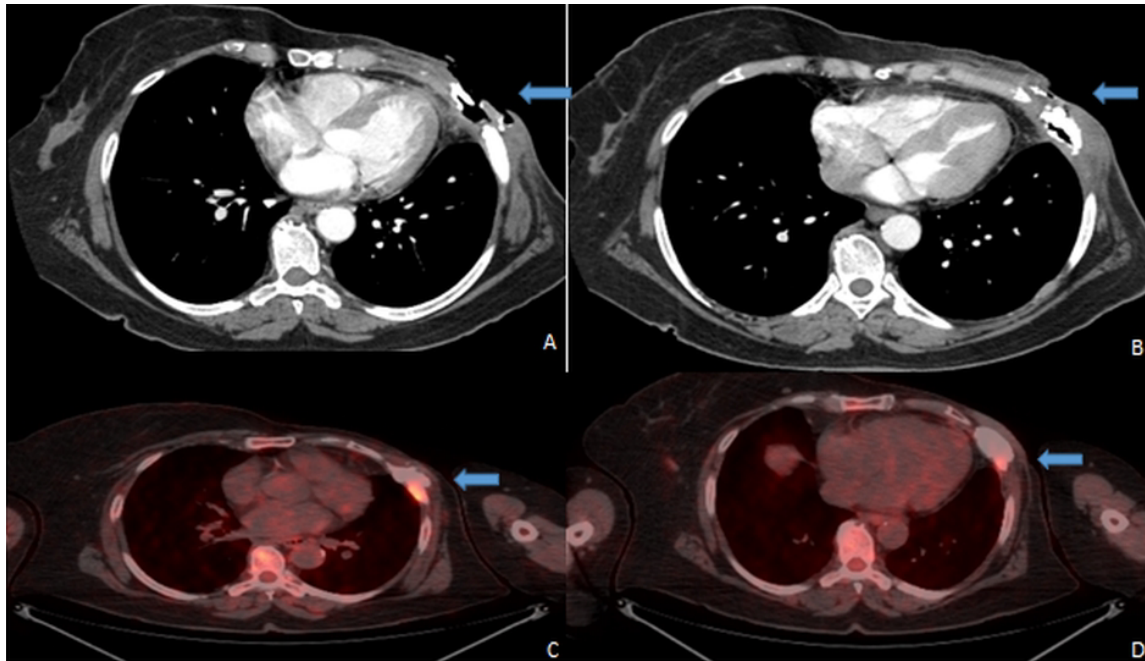

Figure 1:

A,B: Chest wall invasion of invasive ductal carcinoma , thorax-CT images, marked with blue arrow

C,D: Chest wall invasion of invasive ductal carcinoma , PET/ CT images.(SUVmax:6,4), marked with blue arrow

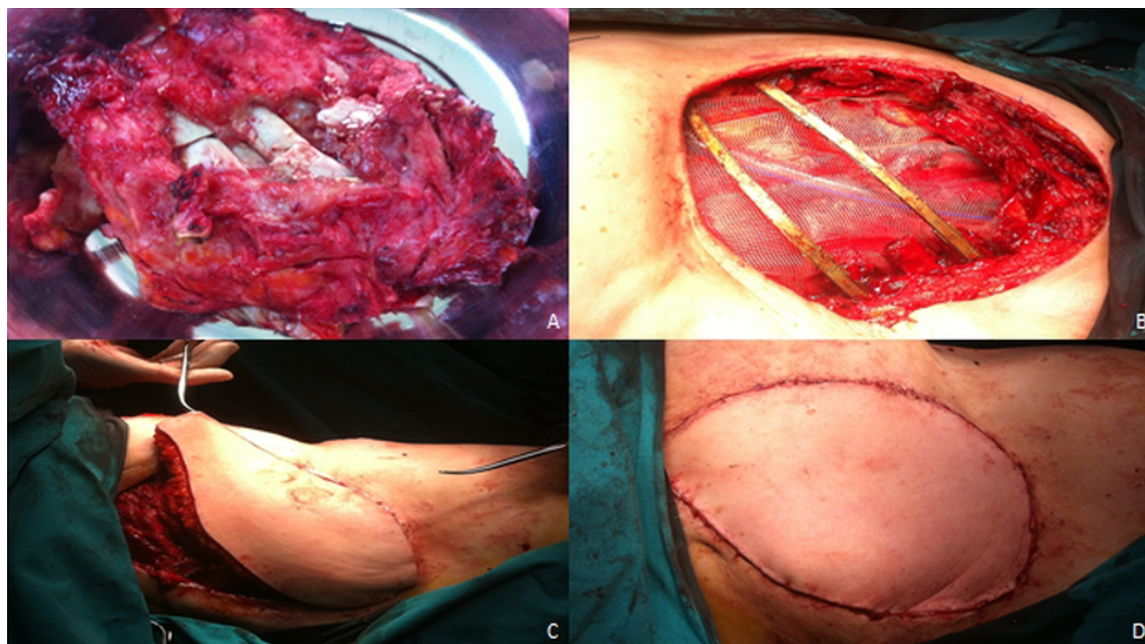

Figure 2:

A: Macroscopic view of tumor after resection.

B: The intraoperative view of reconstruction with titanium bar and prolene mesh.

C,D: The intraoperative view of reconstruction with latissimus dorsi musculo cutaneous flap.

or II disease is thought to be between 4% and 20% [4]. Clear surgical margins important for local control in chest wall invasion of BC. 3-20% chest wall recurrence may reveal after mastectomy. It depends on number of axillary nodes involved. 30% of this tumors have distant metastasis at time of chest wall involve mentdiagnosis [5]. However, a detailed analysis of isolated chest wall recurrence ssuggested that local recurrence was associated with a median survival of 5.6 years

and a 10-year survival of 30% [6]. In our case surgical margin was clear and there was no axillary node involvement and had no distant metastasis.

It is often thought that local breast cancer recurrence always indicates the presence of distant metastases [7].

Radiotherapy is indicated for patients under going mastectomy

as surgical management for breast cancer treatment when clinical or pathologic tumor and nodal features predict risk of local/regional recurrence. Such features include: tumor size ≥ 5 cm, inadequate surgical margins; skin, facial, or skeletal muscle invasion; dermally lymphatic invasion; poorly differentiated tumor histology; four or more lymph nodes positive; gross extra capsular tumor or nodal extension into soft tissues; and matted lymph nodes or enlarged lymph nodes > 2 cm. Patients who were treated with irradiation after mastectomy can develop local/regional recurrences despite such adjuvant therapy [8]. But the best use of radiotherapy seems to be adjuvant post-operative treatment after R1 chest wall resection, a situation in which overall survival and disease free survival rates are then similar to those seen after R0 chest wall resection [9]. The most important risk factor for failure of surgical resection in local recurrences is an insufficient safety margin. Confining the section of the soft tissues is associated with recurrence rates of up to 62% [10].

Conclusion

In conclusion; invasive ductal breast cancer can be arisen by local recurrence even after many years. Recurrences developing in the chest wall can be successfully treated with synthetic and autologous grafts. Surgery should be preferred against other, less-aggressive treatments such as radiation therapy in appropriate patients

References:

1. Siahpush M, Singh GK. "Sociodemographic Variations in Breast Cancer Screening Behavior Among Australian Women: Results from The 1995 National Health Survey". *Preventive Medicine*. 2002 Aug; 35(2): 174-180.
2. D'Souza N, Darmanin G, Fedorowicz Z. Immediate versus delayed reconstruction following surgery for breast cancer. *Cochrane Database Syst Rev*. 2011 Jul;b (7):1-24.
3. Pairolero PC. In Shields TW, Lo Cicero J, Poon RB, eds. Chestwall reconstruction. *General Thoracic Surgery*. 5th ed. Philadelphia: Williams & Wilkins; 2000. 599-608.
4. Ames FC, Balch CM. Management of local and regional recurrence after mastectomy or breast-conserving treatment. *Surg Clin North Am*. 1990 Oct; 7(5): 1115-1124.
5. Liberman L. Breast MR imaging in assessing extent of disease. *Magn Reson Imaging Clin N Am*. 2006 Aug; 14(3):339-349.
6. Kamby, Sengelov L. Pattern of dissemination and survival following isolated local regional recurrence of breast cancer: a prospective study with more than 10 years of followup. *Breast Cancer Res Treat*. 1997 Sep; 45(2): 181-192.
7. Friedel G, Kuipers T, Engel C, Schopf C, Veit S, et al. Full-thickness chestwall resection for locally recurrent breast cancer. *Thorac Surg Sci*. 2005 Aug; 2: 1-5.
8. Taylor ME. Breast Cancer: Chest Wall Recurrences. *Current Treatment Options in Oncology*. 2002 Apr; 3(2): 175-177.
9. Faneyte IF, Rutgers EJ, Zoetmulder FA. Chestwall resection in the treatment of locally recurrent breast carcinoma: indications and outcome for 44 patients. *Cancer*. 1997 Sep; 80(5): 886-891.
10. Probstfeld MR, O'Connell TX. Treatment of locally recurrent breast carcinoma. *Arch Surg*. 1998 Oct; 124(10): 1127-1129.